1/10

Figure 1.



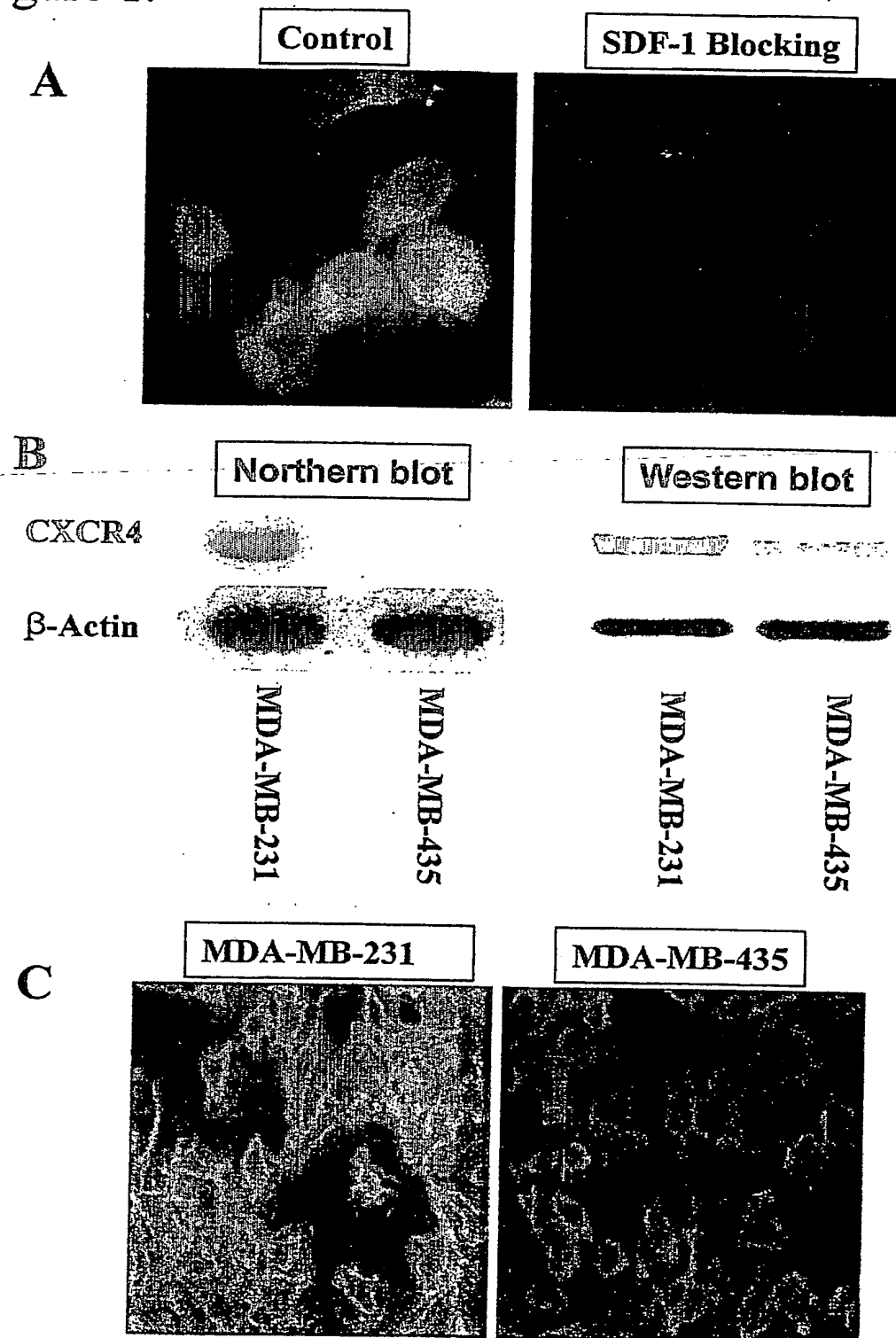

2/10

D
MDA-MB-435



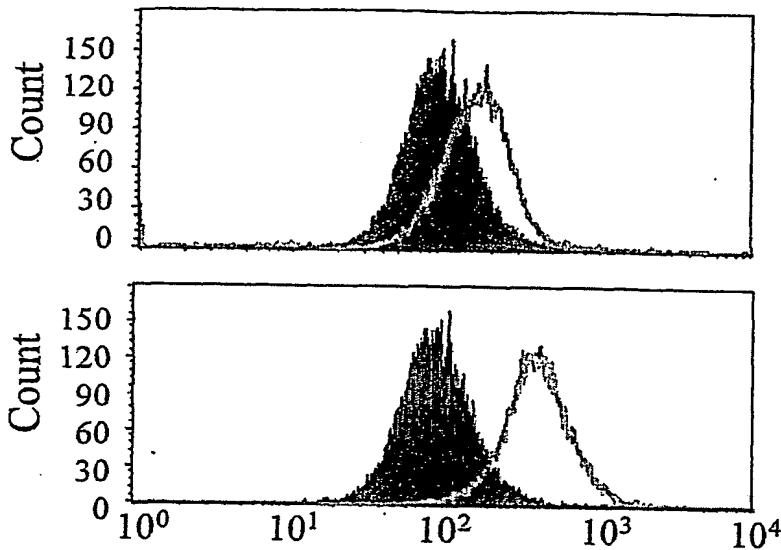

MDA-MB-231

E

Rhodamine

Cytox-blue

Merge

Primary breast tumor



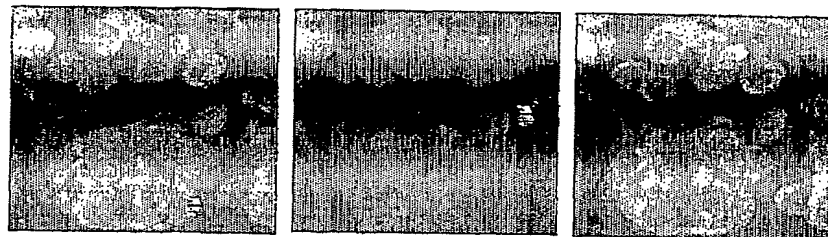

Secondary breast tumor in lymph node



DCIS

Normal breast tissue



3/10

Figure 2.

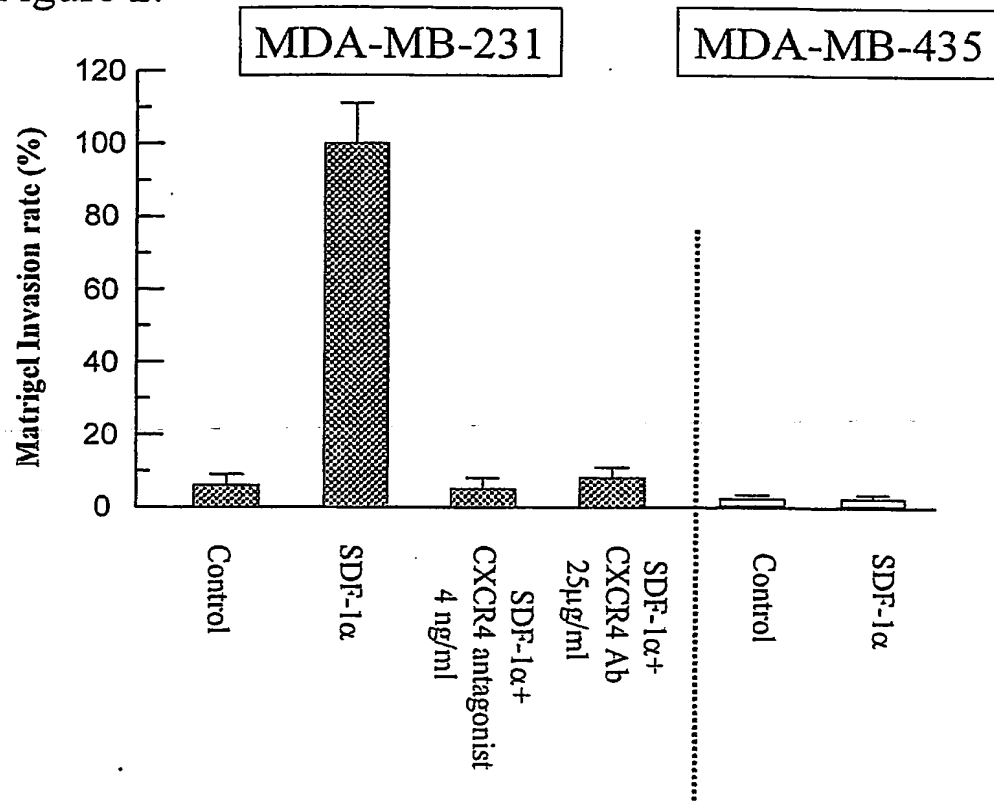

4/10

Figure 3.

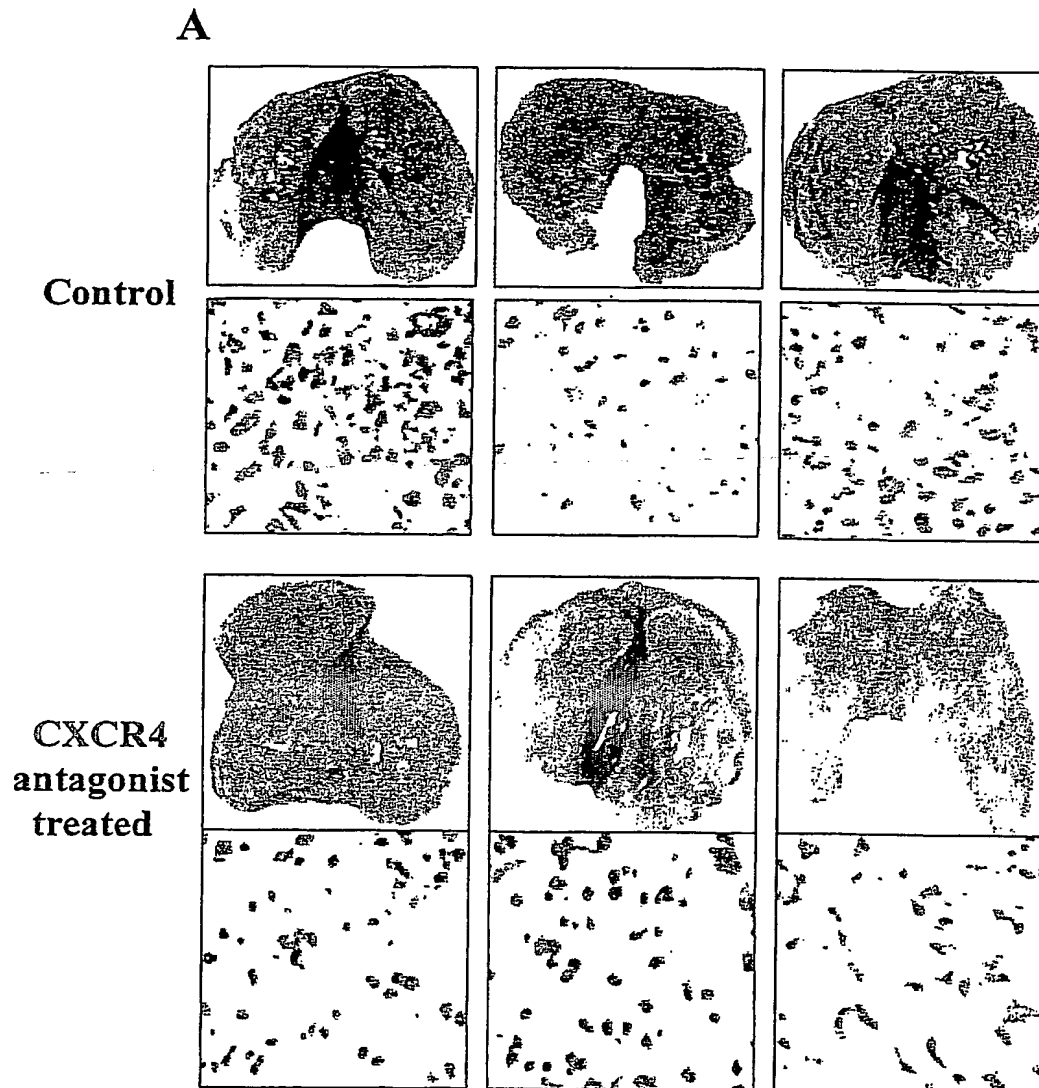

5/10

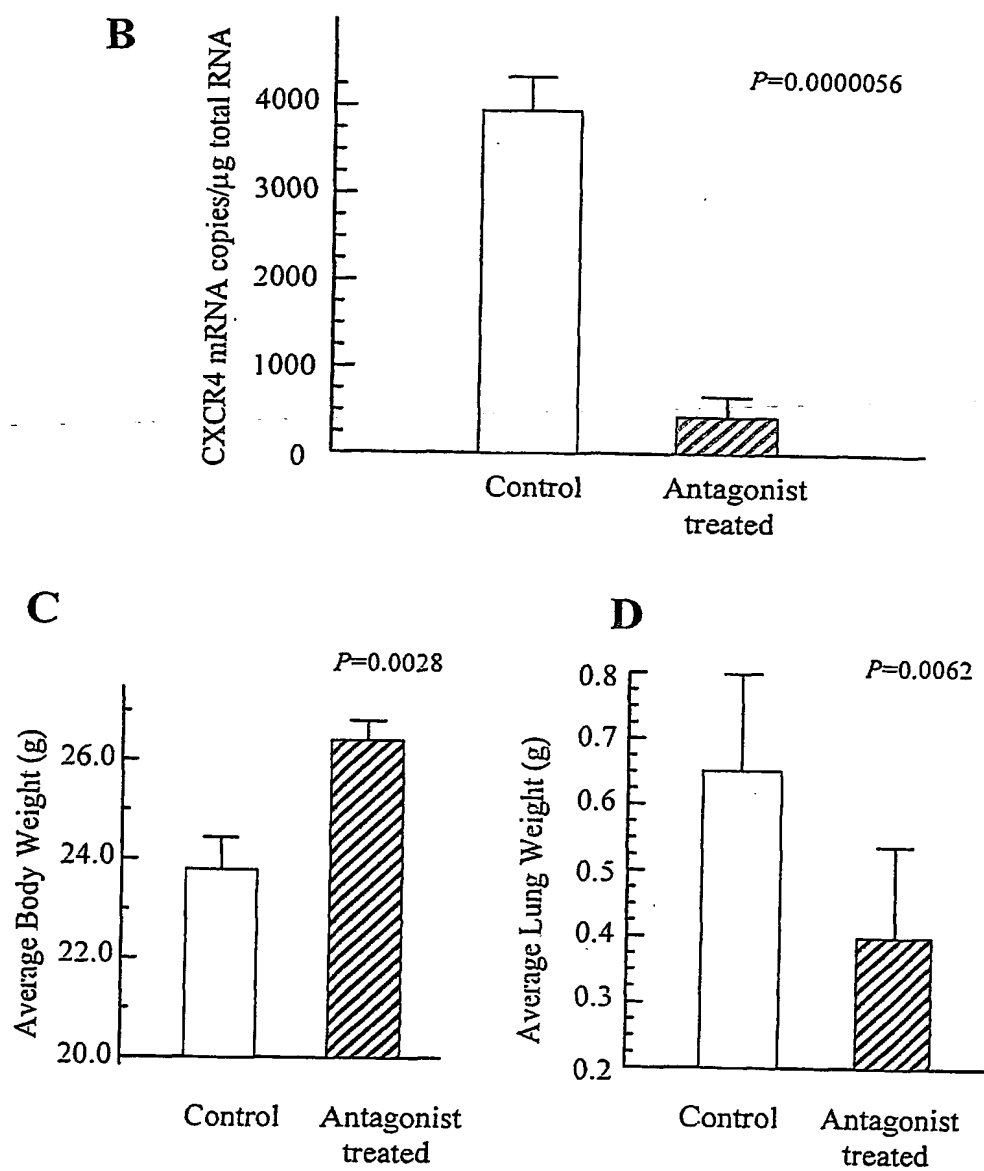

6/10

Figure 4.

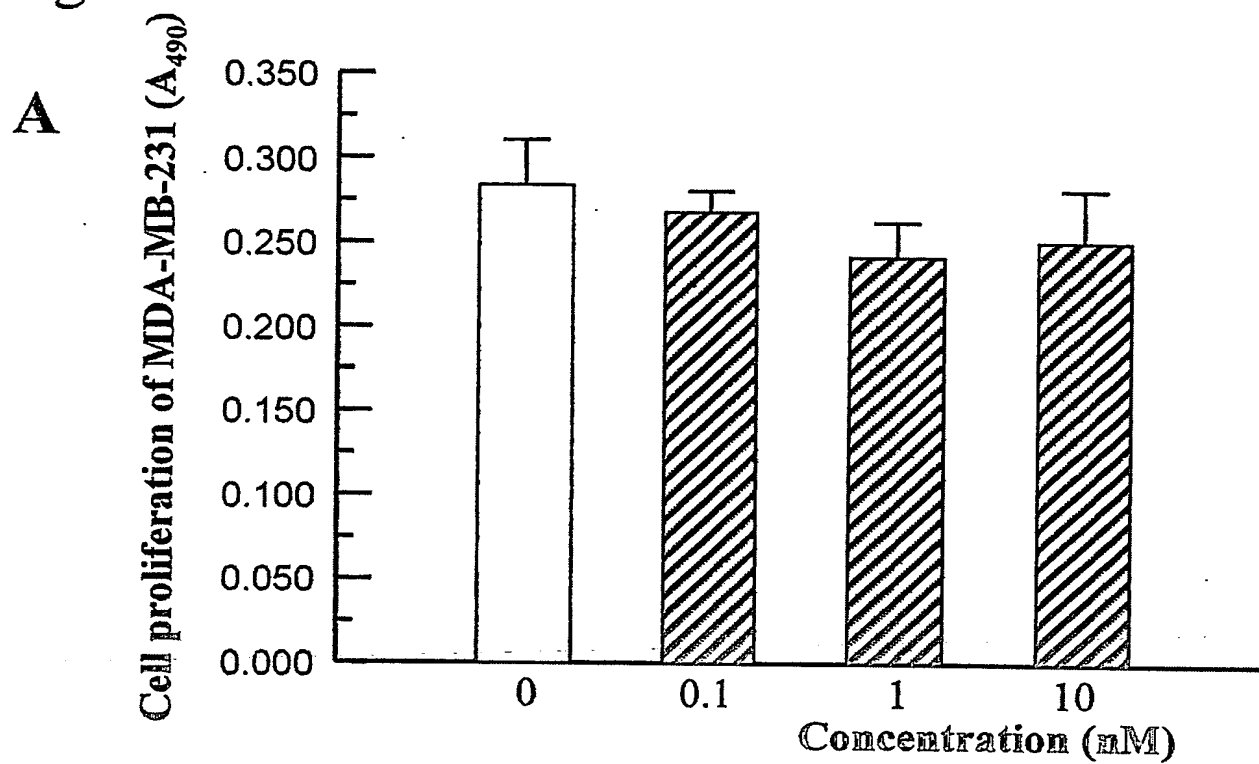

**B**

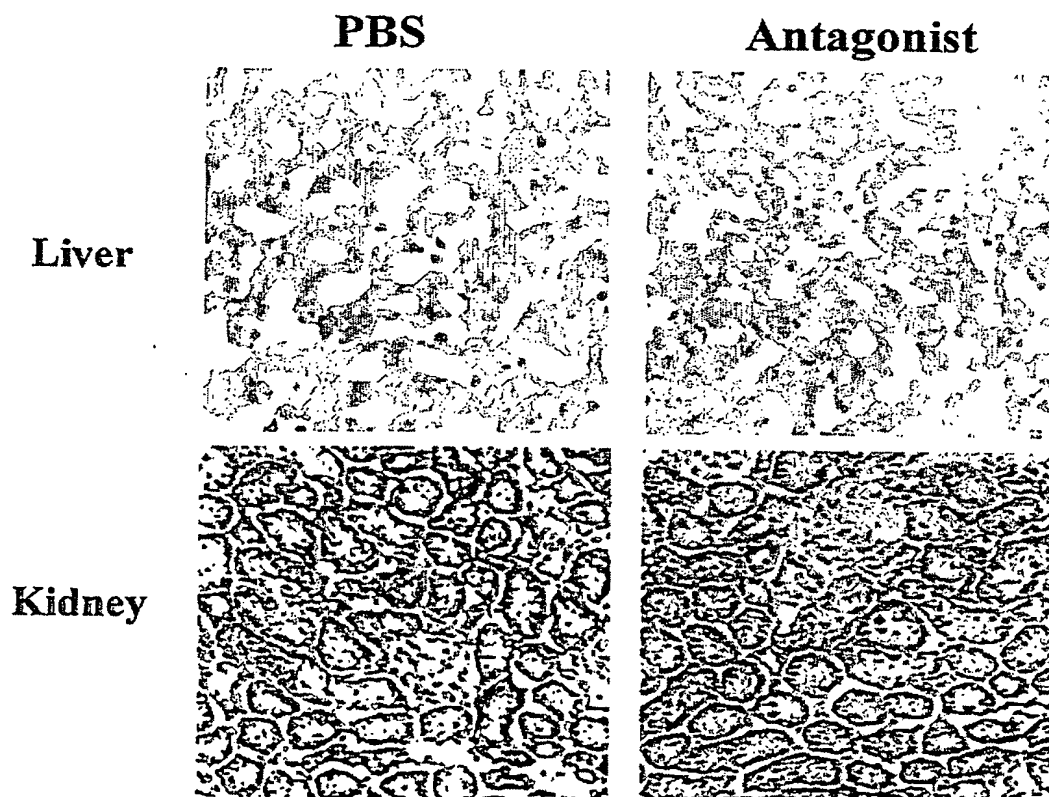

7/10



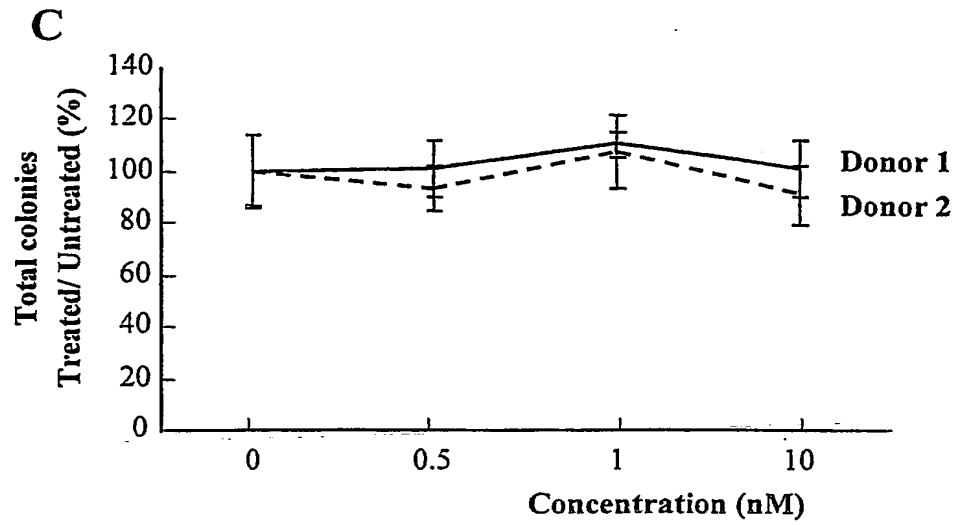

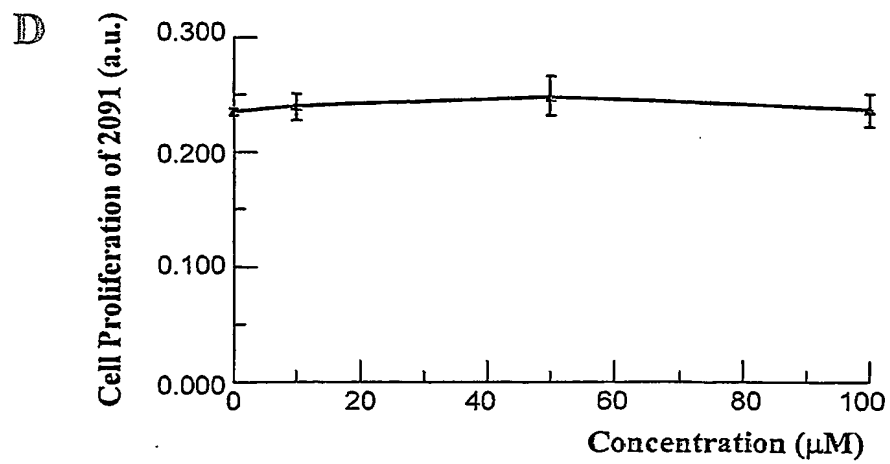

8/10

Figure 5**a**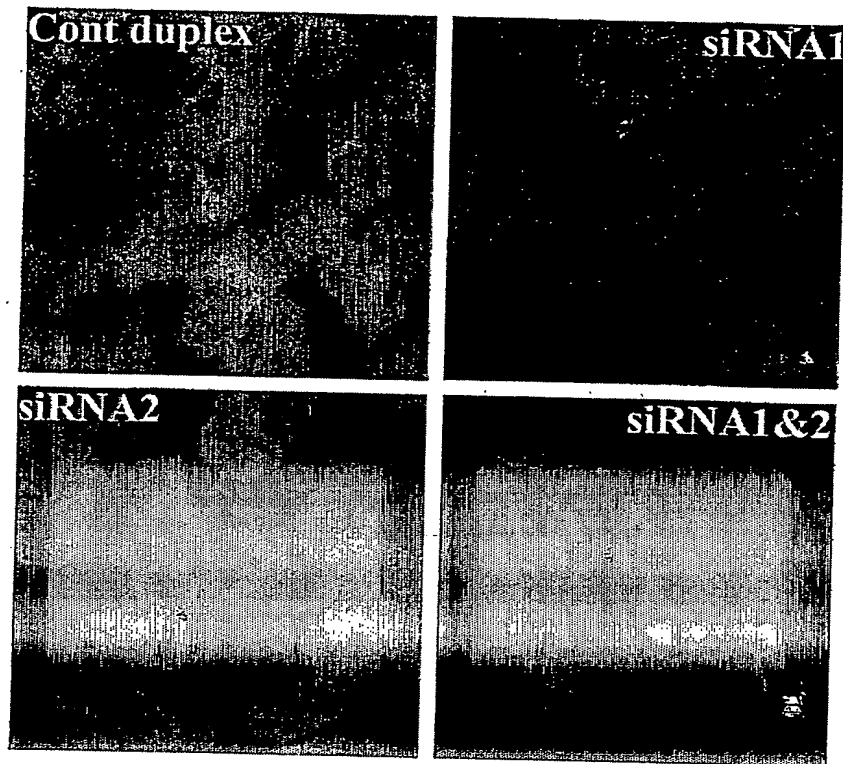 **b**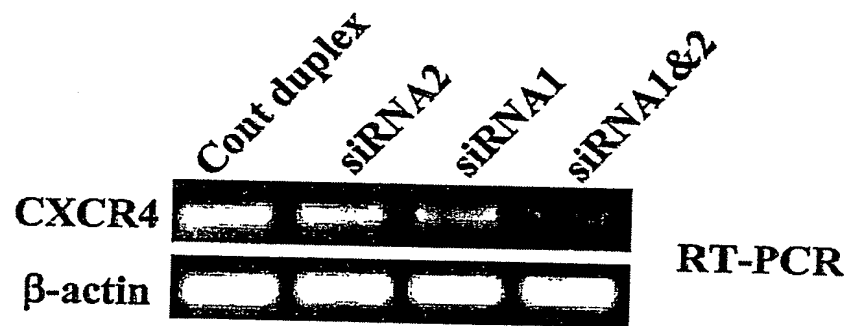 **c**

9/10

Figure 6

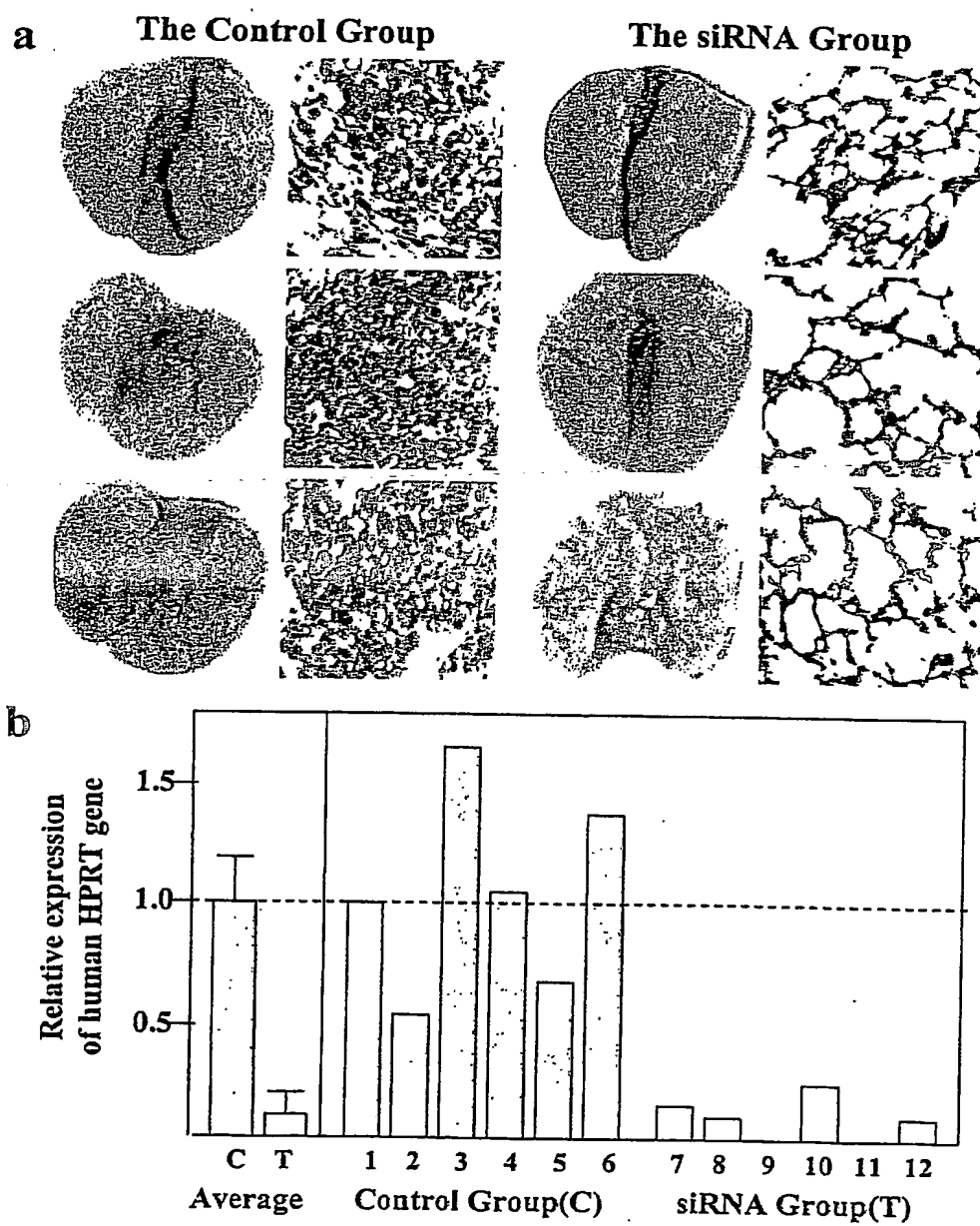

10/10

Figure 7**a**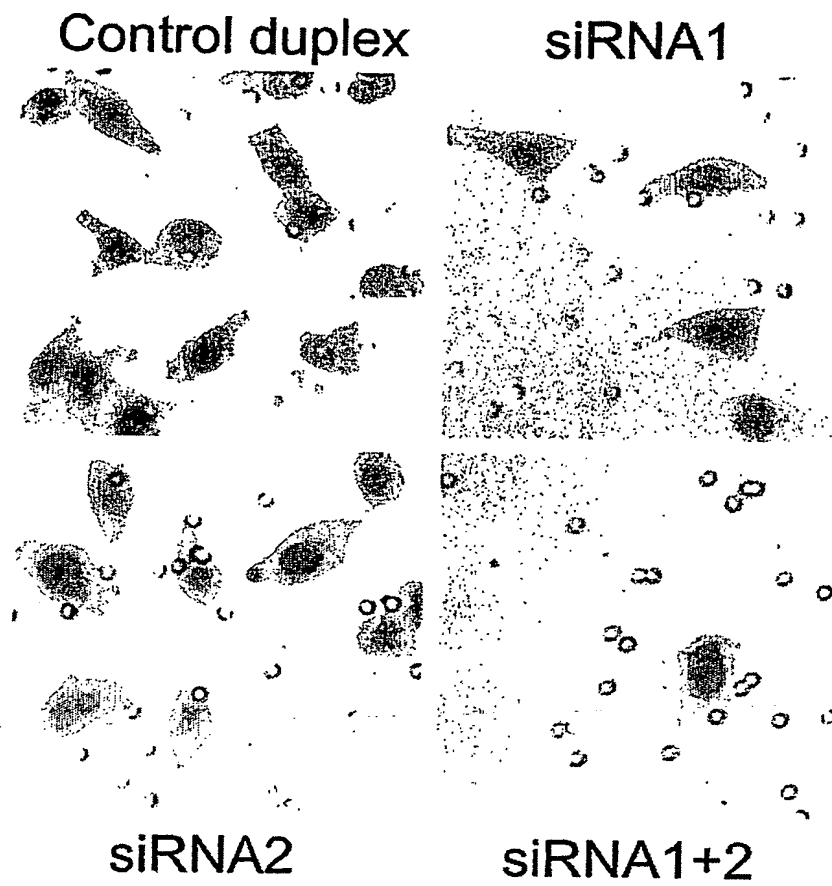 **b**